Part A

**Lymphatic malformation: Diagnosis, Management and treatment (Simple LM, Common LM)**



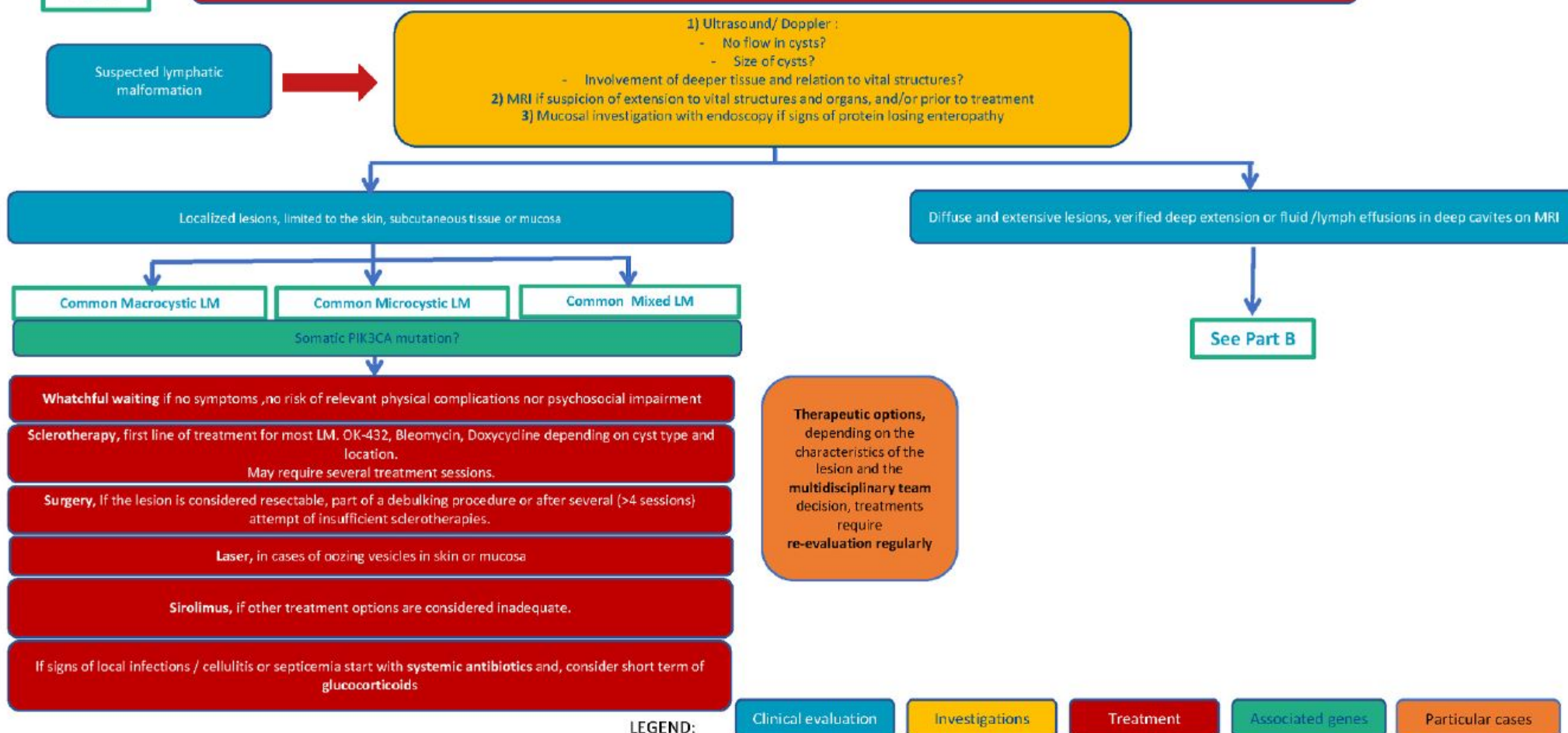

**Fig. 6.** Management of localized common lymphatic malformations; microcystic-, macrocystic- and mixed LM.